Reconstruction After Posterior Cranial Fossa Surgery—Case Report of Application of a Synthetic Tissue Sealant to Augment Dural Closure

Nicholas D Coppa, MD¹ and Johnny B Delashaw Jr, MD²

1. Assistant Professor of Neurological Surgery; 2. Professor and Vice Chairman of Clinical Affairs, Department of Neurological Surgery, Oregon Health & Science University

Abstract

Cerebrospinal fluid (CSF) leakage following cranial surgery is a well-described and potentially devastating complication, particularly in posterior cranial fossa surgery. If untreated, a persistent CSF leak can evolve into wound breakdown, a surgical-site infection, and meningitis. The morbidity of a complication following a cranial operation is harmful to the patient. Additionally, complications are a source of elevated medical costs. Numerous reconstruction strategies have been developed to thwart the ill effects of CSF leaks on patient outcomes and healthcare finances. This case report illustrates the method employed at our institution to repair posterior fossa defects following surgery in the cerebellopontine angle.

Keywords

Reconstruction, posterior fossa surgery, dural closure, dural repair, dural sealant, cerebrospinal fluid (CSF) leak

Disclosure: Nicholas D Coppa, MD, has no conflicts of interest to declare. Johnny B Delashaw Jr, MD, is a paid consultant to Covidien. Received: August 4, 2009 Accepted: January 8, 2010 DOI: 10.17925/USN.2010.05.02.85 Correspondence: Nicholas D Coppa, MD, Department of Neurological Surgery, Mail code CH8N, Oregon Health & Science University, 3303 SW Bond Avenue, Portland, OR 97239. E: coppan@ohsu.edu

Post-operative cerebrospinal fluid (CFS) leakage can be a challenging and potentially hazardous problem following many complex cranial procedures.¹⁻³ This is especially true for surgical approaches to the skull base because a watertight dural reconstruction is not always feasible and CSF pulsation waves are greatest in this location.^{1,3} CSF fistulas into the soft tissues at the base of the skull can cause pseudomeningoceles, which often become very painful and debilitating.^{1,2} In addition, drainage of spinal fluid from the skin increases the risk for surgical-site infections and meningitis.^{1,2}

Techniques for dural reconstruction and closure include incorporation of autologous tissue, such as pericranium or fascia lata, to complete dural closure.⁴ This can be augmented with 'muscle plugs' to close additional small defects in the suture line. Even with these techniques, however, it is impossible to ensure a watertight dural closure because of the holes in the dura that are created by the surgical needle during suturing. Several commercially available synthetic grafting materials can also be used to augment dural closure.⁵⁻⁷ They are applied in either a 'suturable' or 'onlay' fashion depending on the anatomical location. Lastly, temporary CSF diversion can be employed via a lumbar or external ventricular drain to reduce the pressure gradient across the dural closure until it 'seals.'⁸

At our institution, we have been using the DuraSeal™ (Covidien) dural sealant system since its US Food and Drug Administration (FDA) approval for use in dural closure after cranial operations.^{9,10} It has been

successfully incorporated into closures for supratentorial, posterior fossa, and lateral skull base procedures. It has been applied as a stand-alone sealant and as an adjunct over a piece of dural grafting material or adipose tissue without any complications specifically referable to its use.

Presentation

A 47-year-old woman presented to our institution with a report of decreased hearing on the left side and balance problems. It came to her attention because she noted that she gradually became unable to use the phone with her left ear. The remainder of her history was unremarkable. On physical examination, she was non-focal with the exception of hearing loss on the left, which was confirmed with formal audiometric testing and determined to be of the sensorineural variety. A pre-operative contrasted magnetic resonance image (MRI) of the brain demonstrated an approximately 3cm homogeneously enhancing lesion centered on the left internal auditory canal. There was minimal extension into the porus acusticus internus. The radiographic appearance was suspicious for a meningioma of the cerebellopontine angle (see *Figure 1*).

Operation

A left lateral suboccipital craniectomy (retrosigmoid) was performed. To ensure sufficient lateral exposure, decompression of the transverse and sigmoid sinuses was carried out, necessitating partial entry and drilling of the posterior mastoid air cells. The dura was opened in a Ushaped fashion based medially so that the dural leaflet would serve as

Figure 1: Axial and Coronal Magnetic Resonance Images

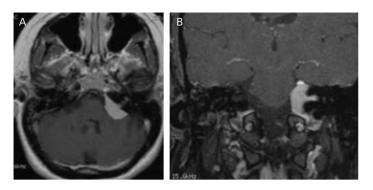

Axial (A) and coronal (B) T₁ magnetic resonance images after gadolinium, demonstrating a homogeneously enhancing mass centered on the left cerebellopontine angle with intracanalicular extension.

Figure 2: Dural Closure with Sutured Graft

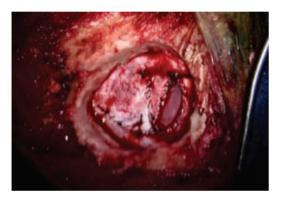

Dural closure after suboccipital craniotomy for resection of an acoustic neuroma. Note the approximated dura augmented with a sutured dural graft (Lyoplant).

Figure 3: Application of DuraSeal Sealant

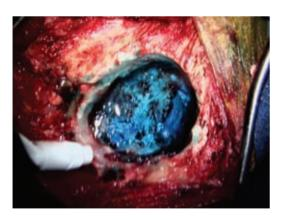

Non-aerosolized application of a thin layer of DuraSeal sealant to the entire dry dural surface after removing overlying blood clots.

a protective barrier over the underlying cerebellum. The dural margins along the venous sinuses were retracted with several interrupted tackup sutures. Intradurally, the adhesions between the tumor and the neurovascular structures of the cerebellopontine angle (CPA) were lysed, providing ample exposure for tumor resection. To resect the

Figure 4: Covering Defect with Titanium Mesh

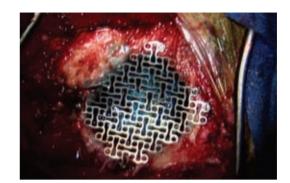

A piece of titanium mesh is used to cover the craniectomy defect. The mesh is secured to the calvarium using screws. It is bent to create a concavity so that it can serve as scaffolding for application of the bone cement.

Figure 5: Filling in the Defect with Norian Bone

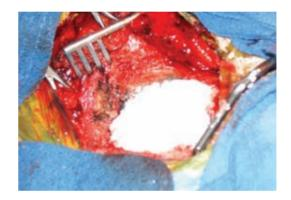

A modest amount of norian bone source is applied to fill in the defect. Care is exercised not to forcefully push the bone source through the mesh to avoid extradural mass effect. A moistened surgical sponge is placed over the bone source for five minutes, allowing it to harden.

Figure 6: Axial Magnetic Resonance Imaging and Computed Tomography

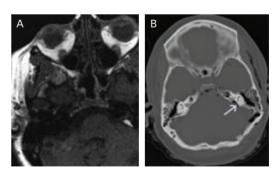

A: Axial T₁ magnetic resonance image pre-gadolinium demonstrating intracranial fat graft over the portion of the petrous bone drilled for intracanalicular access. B: Axial computed tomograph windowed for bone demonstrating the titanium mesh/norian cranioplasty of the lateral occipital bone.

portion of the tumor that extended into the internal auditory canal, a partial anterior petrosectomy was performed. The dura overlying the canal was incised sharply and reflected. A high-speed drill was then used to unroof the internal auditory canal (IAC), enabling further tumor resection. Because of entry into the mastoid air cells and drilling of the

porus acusticus, reconstruction was critical to prevent leakage of CSF. Bone wax was applied to the exposed edges of the petrous bone surrounding the IAC. A small piece of fat was gently placed over the region of the IAC, exercising caution to prevent mass effect on the surrounding nerves. The dura was reapproximated with interrupted suture. A dural graft (Lyoplant, bovine pericardium) was sutured into place (see Figure 2). The exposed mastoid air cells were occluded with a generous amount of bone wax. After removal of overlying blood clots, the dural surface was dried in preparation for the tissue sealant. A thin layer of DuraSeal sealant was then applied with the nonaerosolized tip applicator over the entire dural surface to complete the closure in a watertight fashion (see *Figure 3*). Because a craniectomy was performed, cranial reconstruction required a cranioplasty. A small piece of titanium mesh was fashioned in the shape of the skull defect and secured in place with several screws. The mesh was bent to achieve a concave contour (see Figure 4). Norian bone source was used to fill the defect until a smooth cranial contour resembling the normal occipital bone was obtained (see Figure 5). The patient did not undergo CSF diversion via lumbar drainage post-operatively.

Follow-up

The patient has been followed for five months post-operatively. She has healed completely without clinical or radiographic evidence of CSF leak (see *Figure 6*). Her neurological exam is normal with the exception of left-sided sensorineural hearing loss (present pre-operatively). Subjectively, she reports some occasional dizziness. During the recovery process, there was no suggestion of pseudomeningocele, drainage of spinal fluid into the sinus cavities, or infection.

Discussion

Incorporation of DuraSeal dural sealant into the process of cranial reconstruction after complex skull base procedures has low morbidity.⁹ The consequences of a persistent post-operative CSF leak can potentially become very problematic. The benefits afforded by DuraSeal

sealant, namely its high cohesive strength and strong tissue adherence, in a product that is quick to assemble and easy to use, render it a valuable tool in the neurosurgeon's armamentarium. As such, we routinely use DuraSeal dural sealant in a variety of applications.

This case report features the DuraSeal[™] dural sealant system. In the US, the DuraSeal[™] system has pre-marketing approval and is intended for use as an adjunct to sutured dural repair during cranial surgery to provide watertight closure.



Nicholas D Coppa, MD, is an Assistant Professor of Neurological Surgery at the Oregon Health & Science University. His clinical interests include skull base neurosurgery, neuro-oncology, cerebrovascular disorders, pituitary disorders, trigeminal neuralgia, cranial and spinal radiosurgery, microsurgery, and neuroanatomy. His most recent writing appears in the *Journal of Hematology and Oncology and Cancer Research*. Dr Coppa is a member of the American Association of Neurological Surgeons (AANS)

and the Congress of Neurological Surgeons. He earned his MD in 2002 from Georgetown University School of Medicine, and completed both an internship in general surgery and a residency in neurosurgery at Georgetown University Hospital. He went on to Oregon Health & Science University for a fellowship in skull base neurosurgery.



Johnny B Delashaw Jr, MD, is a Professor and Vice Chairman of Clinical Affairs in the Department of Neurological Surgery, Chief of the Division of Neurooncology and Skull Base Surgery, Co-Director of the Oregon Health & Science Skull Base Laboratory, a Professor of Otolaryngology/Head and Neck Surgery, and a Professor in the Department of Neurology at the Oregon Health & Science University. He writes and presents regularly on his clinical interests in skull base

surgery, neuro-oncology, cerebrovascular disease, stroke, and cranial nerve physiology, and his research interests in microvascular physiology, tumor angiogenesis, cranial nerve physiology, and skull base surgery techniques. Professor Delashaw graduated from the University of Washington School of Medicine, and completed residencies in general surgery and neurosurgery and a fellowship in microvascular research at the University of Virginia.

- Liu JK, Saedi T, Delashaw JB, McMenomey SO, Management of complications in neurotology, *Otolaryngol Clin N Am*, 2007;40:651–67.
- Grotenhuis JA, Costs of postoperative cerebrospinal fluid leakage: 1-year, retrospective analysis of 412 consecutive nontrauma cases, Surg Neurol, 2005;64:490–94.
- Selesnick SH, Liu JC, Jen A, Newman J, The incidence of cerebrospinal fluid leak after vestibular schwannoma surgery, Otol Neurotol, 2004;25:387–93.
- 4. Fishman AJ, Marrinan MS, Golfinos JG, et al., Prevention and management of cerebrospinal fluid leak following vestibular

 schwannoma surgery, *Laryngoscope*, 2004;114:501–5.
Van Calenbergh F, Quintens E, Sciot R, et al., The use of Vicryl Collagen as a dura substitute: a clinical review of 78 surgical cases, *Acta Neurochir (Wien)*, 1997;139:120–23.

- von Wild KR, Examination of the safety and efficacy of an absorbable dura matter substitute (Dura Patch) in normal applications in neurosurgery, Surg Neurol, 1999;52:418–25.
- Lebowitz RA, Hoffman RA, Roland JT Jr, Cohen NL, Autologous fibrin glue in the prevention of cerebrospinal fluid leak following acoustic neuroma surgery, *Am J Otol*, 1995;16:172–4.
- Fishman AJ, Hoffman RA, Roland JT Jr, et al., Cerebrospinal fluid drainage in the management of CSF leak following acoustic neuroma surgery, *Laryngoscope*, 1996;106:1002–4.
- Cosgrove GR, Delashaw JB, Grotenhuis JA, et al., Safety and efficacy of a novel polyethylene glycol hydrogel sealant for watertight dural repair, J *Neurosurg*, 2007;106: 52–8.
- Preul MC, Bichard WD, Spetzler RF, Toward optimal tissue sealants for neurosurgery: use of a novel hydrogel sealant in a canine durotomy repair model, *Neurosurgery*, 2003;53:1189–99.