Cortical Superficial Siderosis of the Central Nervous System – An Overview

Jacques L De Reuck

Professor, Stroke Research Team, Université Lille Nord de France, Lille, France

Abstract

Cortical superficial siderosis (cSS) is observed on gradient echo T2*-weighted magnetic resonance imaging (MRI) as a hypo-intensity outlining the convexity of the cerebral hemispheres. It is composed of haemosiderin deposits in the subpial space. It was initially thought to be a rare condition but with 7.0 Tesla (T) MRI it appears to be not uncommon. Its symptomatology depends on the underlying cortical pathology. Diffuse cSS is mainly related to the sequels of an underlying lobar haematoma, mainly due to cerebral amyloid angiopathy (CAA). Focal cSS is more due to cortical microinfarcts, that underwent haemorrhagic transformation, rather than due to cortical microbleeds. cSS is not only found in patients suffering from CAA but also in those suffering from several neurodegenerative dementia syndromes and after cerebral trauma.

Keywords

Cortical superficial siderosis, T2*-weighted magnetic resonance imaging, cerebral amyloid angiopathy, lobar haematoma, cortical microbleed, cortical microinfarct

Disclosure: The author has no conflicts of interest to declare.

Received: 18 April 2014 Accepted: 29 April 2014 Citation: European Neurological Review, 2014;9(1):68–70 DOI:10.17925/ENR.2014.09.01.68 Correspondence: Jacques De Reuck, Leopold II Jaan 96, 9000 Ghent, Belgium. E: dereuck.j@gmail.com

Cortical superficial siderosis (cSS) of the central nervous system is considered a rare condition, observed on gradient echo T2*weighted magnetic resonance imaging (MRI) as a typical signal hypointensity outlining the brain surface. It is detected as a characteristic curvilinear pattern preferentially affecting the cerebral convexities.¹ It reflects haemosiderin deposition in the subpial space, which cannot be removed from the subarachnoid space by the cerebrospinal fluid circulation.² In the population-based Rotterdam Scan Study, using a 1.5-Tesla (T) MRI, the overall incidence of SS was found to be 0.7 %. all of whom had cortical microbleeds in their vicinity.³ It has to be distinguished from the rare classic neurodegenerative syndrome in which SS mainly affects the brainstem and cerebellum. The age of onset of this syndrome ranges from 14 to 77 years leading to death after 1 to 38 years. It is now accepted that classic SS is the result of chronic subarachnoid haemorrhage due to dural pathology or a cervical root lesion, a vascular tumour or a vascular abnormality.4 Table 1 summarises the frequency of the most common clinical symptoms in this syndrome.

Aetiological Classification

Many disease entities can give raise to cSS: they can have a traumatic (see *Figure 1*) or a non-traumatic origin (see *Table 1*). In cSS, with a predilection for the cerebral convexity, cerebral amyloid angiopathy (CAA) is considered as the most common cause in elderly individuals.⁵ cSS is reported in 60.5 % of histologically proven cases of CAA⁶ and in 40 % of a clinico-radiological correlation study.⁷ Some authors have even proposed to include cSS in the Boston diagnostic criteria for CAA;^{4,7} however, a definite diagnosis of CAA requires a full postmortem examination.⁸

In our post-mortem 7.0-T MRI study with neuropathological correlates, 45 (37.5 %) out of a series 120 brains of patients with various neurodegenerative and cerebrovascular diseases were found to have SS. Although CAA was the most common cause (33.3 %) it could also be observed in brains of patients with pure Alzheimer's disease (AD), frontotemporal lobar degeneration, Lewy body disease, progressive supranuclear palsy, corticobasal degeneration and thrombo-embolic strokes.⁹

Pathogenesis

The preferential aetiology is different according to the extension of the cSS. In diffuse cSS, involving more than three gyri sequels of a lobar haematoma, mainly due to CAA, is the underlying cause (see *Figure 2*). In focal cSS, involving fewer than three gyri cortical infarcts, due to atherosclerosis or CAA are most frequently observed (see *Figure 3*). They are responsible for 67 % of focal cSS compared with 33 % due to cortical microbleeds.⁹ Also, in a recent study, showing that SS is a warning sign for future intracranial haemorrhage, the incidence of the concomitant occurrence of cSS and microbleeds was found to be low.¹⁰ A possible explanation is that microbleeds in CAA brains are mainly located in the deep cortical layers and do not frequently extend up to the cortical surface.¹¹ On the other hand, cortical microinfarcts more frequently involve the cortical surface⁹ and leakage of blood develops with time, leading to some degree of haemorrhagic transformation in initially white infarcts.¹²

Clinical Presentation

The symptomatology of cSS is determined by the underlying cause and disease. In diffuse cSS the clinical presentation will

Figure 1: T2* Sequence on a 1.5-T Magnetic Resonance Imaging of the Brain of a 69-year old Man with a Fall on the Back of his Head

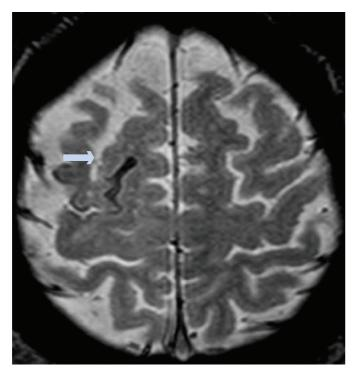

Presence of a right focal high-frontal cortical superficial siderosis (arrow), probably due to an underlying small contusional lesion.

mainly depend on the size and the location of the underlying lobar haematoma, due to CAA. 7

Focal cSS may present as transient focal neurological episodes such as 'aura-like' spreading paraesthesias, visual flickering, limb jerking, limb weakness, dysphasia or vision loss.¹³ These attacks are frequently recurrent and stereotyped.¹⁴ Focal seizures and migrainous auras may also be presenting symptoms.¹⁵

Patients with AD associated to cSS performed worse in the minimental state examination than those without cSS.¹⁶ In a memory clinic population the incidence of cSS is higher in patients with AD than in those with mild cognitive impairment and other dementia types.¹⁷ Also the clinical presentation of AD with cSS due to CAA is different with mainly prominent aphasia, greater than impaired episodic memory.¹⁸

Treatment

Lipid-soluble deferiprone has been started in some classic SS trials,¹⁹ but the drug cause significant side effects.²⁰ However, in cSS it is more important to treat the underlying cause than the residues of the subpial bleed. In cases of diffuse cSS the main cause will be a lobar haematoma and prior antithrombotic or anticoagulant agents should be stopped. On the other hand, one can discuss whether the observation of focal cSS should not be an indication to start with an antithrombotic drug.

Discussion

cSS should not be considered as a separate disease entity but as an epi-phenomenon of an underlying cortical pathology. When observed

Figure 2: Post-mortem Coronal Brain Section of the Right Frontal Lobe on 7.0-T Magnetic Resonance Imaging with T2* Sequence of a Patient Suffering from Cerebral Amyloid Angiography

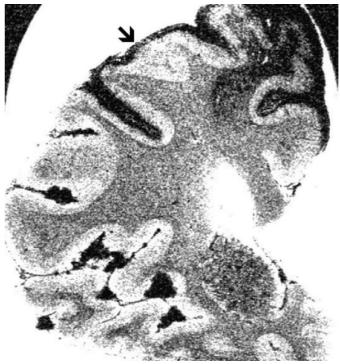

Presence of extensive cortical superficial siderosis as a sequel from an underlying old lobar haematoma (arrow).

Figure 3: Post-mortem Coronal Brain Section of the Left Occipital Lobe on a 7.0-Tesla Magnetic Resonance Imaging with T2* Sequence in a Patient Suffering from Alzheimer's Disease

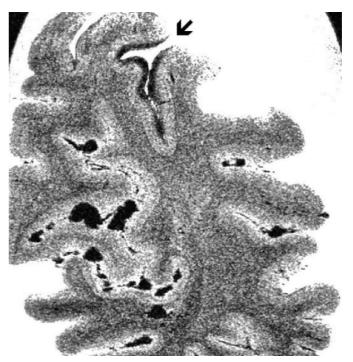

Focal cortical superficial siderosis is observed in one sulcus, bordering a small cortical infarct (arrow).

Table 1: The Clinical Symptoms of Classic Superficial Siderosis of the Central Nervous System

Sensorineural deafness: 95 %	Anosmia: 17 %
Cerebellar ataxia: 88 %	Anisocoria: 10 %
Pyramidal signs: 76 %	Sensory signs: 13 %
Dementia: 24 %	Extraocular motor palsy: <10 %
Bladder disturbance: 24 %	Lower motor neuron signs: <10 %

on MRI it could be considered as an additional argument for the clinical diagnosis of CAA, if associated to posterior microbleeds, lobar haematomas and severe white changes according to the Boston criteria.⁸

In focal isolated cSS one should enlarge the possible diagnoses. Although microbleeds can now easily be detected by conventional structural MRI,

Table 2: Possible Causes of CorticalSuperficial Siderosis

Traumatic Aetiology	Non-traumatic Aetiology
Cerebral haematoma	Cerebral amyloid angiopathy
Cerebral contusion	Vascular malformations
Focal subarachnoidal haemorrhage	Cerebral arteritis
	Infectious aneurysms
	Moya-Moya syndrome
	Severe atherosclerotic stenosis of a
	main cerebral artery
	Posterior reversible vasoconstriction syndrome
	Cerebral venous thrombosis

cortical microinfarct detection requires 7.0-T MRI.²¹ As these machines are not routinely available one can only suspect a cortical microinfarct when no microbleed adjacent to the focal cSS is observed.

- Kumar N, Neuroimaging in superficial siderosis an in-depth look, *AJNR Am J Neuroradiol*, 2010;31:5–14.
 De Reuck J, Reply to the comments of Andreas Charidimou
- and David J Wering, Cerebrovasc Dis, 2013;36:420.
 Vernooij MW, Ikram MA, Hofman A, et al., Superficial siderosis
- Vernooij MW, Ikram MA, Hofman A, et al., Superficial siderosis in the general population, *Neurology*, 2009;73:202–5.
- Linn J, Herms J, Dichgans M, et al., Subarachnoid hemosiderosis and superficial cortical hemosiderosis in cerebral amyloid angiopathy, *AJNR Am J Neuroradiol*, 2008;29:184–6.
- Cuvincuic V, Viguier A, Calviere L, et al., Isolated acute nontraumatic cortical subarachnoid hemorrhage, AJNR Am J Neuroradiol, 2010;31:1355–62.
- Linn J, Halpin A, Demaerel P, et al., Prevalence of superficial siderosis in patients with cerebral amyloid angiopathy, *Neurology*, 2010;74:1346–50.
- Charidimou A, Jager RH, Fox Z, et al., Prevalence and mechanisms of cortical superficial siderosis in cerebral amyloid angiopathy, *Neurology*, 2013;81:626–2.
 Knudsen KA, Rosand J, Karluk D, Greenberg SM, Clinical
- Knudsen KA, Rosand J, Karluk D, Greenberg SM, Clinical diagnosis of cerebral amyloid angiopathy: validation of the Boston criteria, *Neurology*, 2001;56:537–9.

- De Reuck J, Deramecourt V, Cordonnier C, et al., Superficial siderosis of the central nervous system: A post-mortem 7.0-Tesle magnetic resonance study with neuropathological correlates, *Cerebrovasc Dis*, 2013;36:412–7.
- Linn J, Wollenweber FA, Lummel N, et al., Superficial siderosis is a warning sign for future intracranial hemorrhage, *J Neurol*, 2013;260:176–81.
- De Reuck J, Deramecourt V, Cordonnier C, et al., The impact of cerebral amyloid angiopathy on the occurrence of cerebrovascular lesions in demented patients with Alzheimer features: a neuronathological study. *Fur. J.Neurol.* 2011;18:313–8
- features: a neuropathological study, *Eur J Neurol*, 2011;18:313–8.
 Hebbrecht G, Maenhout W, De Reuck J, Comparison of trace element alterations and water content in haemorrhagic and nonhaemorrhagic cerebral infarcts, *Cerebrovasc Dis*, 1994;4:412–6.
- Charidimou A, Peeters A, Fox Z, et al., Spectrum of transient focal neurological episodes in cerebral amyloid angiopathy: multicentre magnetic resonance imaging cohort study and meta-analysis, *Stroke*, 2012;43:2324–30.
 Apoil M, Cogez J, Dubuc L, et al., Focal cortical subarachnoid
- Apoil M, Cogez J, Dubuc L, et al., Focal cortical subarachnoid hemorrhage revealed by recurrent paresthesias: a clinicoradiological syndrome strongly associated with cerebral

- amyloid angiopathy, *Cerebrovasc Dis*, 2013;36:139–44.
 Sakurai K, Tokumaru AM, Nakatsuka T, et al., Imaging spectrum of sporadic cerebral amyloid angiopathy: multifacede features of a single pathological condition, *Incidits Imaging*, 2014: Eputh abaad of print
- Insights Imaging, 2014; Epub ahead of print
 Wollenweber FA, Buerger K, Mueller C, et al., Prevalence of cortical superficial siderosis in patients with cognitive impairment, J Neurol, 2014;261:277–82.
- impairment, J Neurol, 2014;261:277–82.
 Zonneveld HI, Goos JD, Wattjes MP, et al., Prevalence of cortical superficial siderosis in a memory clinic population, Neuropar, 2004;89:409, 704.
- Neurology, 2014;82:698–704.
 Feldman HH, Maia LF, Mackenzie IRA, et al., Superficial siderosis. A potential diagnostic marker of cerebral amyloid angiopathy in Alzheimer disease, *Stroke*, 2008;39:2894–7.
- angiopathy in Alzheimer disease, *Stroke*, 2008;39:2894–7.
 Levy M, Linas R, Pilot safety trial of deferiprone in 10 subjects with superficial siderosis, *Stroke*, 2012;43:120–4.
- Huprikar N, Gossweiler M, Callaghan M, Bunge P, Agranulocytosis with deferiprone treatment of superficial siderosis, *BMJ Case Rep*, 2013; Aug 7 2013.
- Van Veluw SJ, Zwanenburg JJ, Engelen-Lee J, et al., In vivo detection of cerebral cortical microinfarcts with highresolution 7T MRI, J Cereb Blood Flow Metab, 2013;33:322–9.